## Newborn Screen Follow-up for Guanidinoacetate Methyltransferase Deficiency





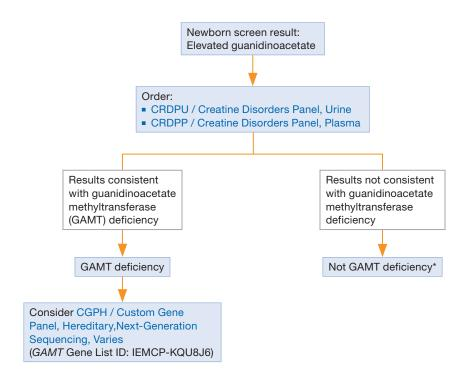

<sup>\*</sup> If clinical suspicion is high, consider brain MR spectroscopy